surgery OSCE

female group_2011

1- Diagnosis. Tension pneumothorax .
Treatment.

2- 2 findings in the picture.
2 lines of treatment.

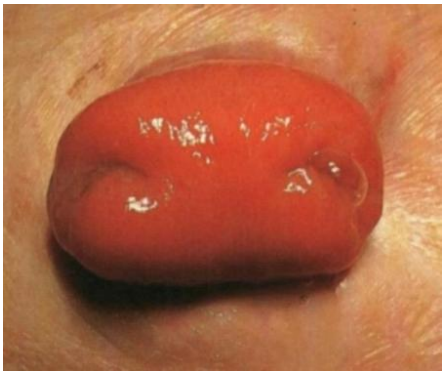

3- Case scenario: patient has a stoma
2 indications.
2 complications.

4- A patient has:
- Umbilical pain the shifts to the left iliac fossa.
- Nausea and vomiting twice.
- Rebound tenderness.
- Temperature= 38.
- WBCs=8000.
- No shift.

Count the Alvarado score of this patient.
Management for this patient.

5- Name this lesion. Pau de orange.
Patho-physiology.
Treatment plan.

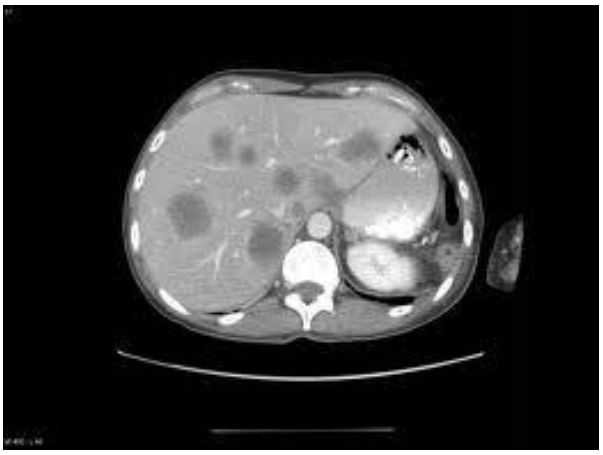

6- CT abdomen. هدي اقرب صورة لقيتها

2 findings in the picture.

2 tests to confirm the diagnosis.

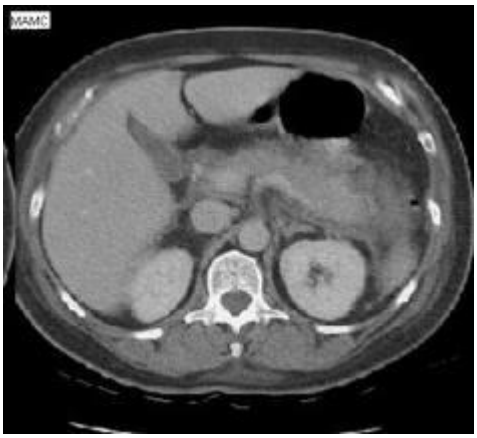

7- 2 complications (this is acute pancreatitis).

2 indications of surgery.

STATIONS

8- Breast_ examination.

9- Lower limb ischemia_ examination.

10- Jaundice _history

ادعولي...